# FOREIGN OBJECT / SUBSTANCE IN EYE

Redness of the eye  
Burning sensation  
Pain  
Excessive tearing



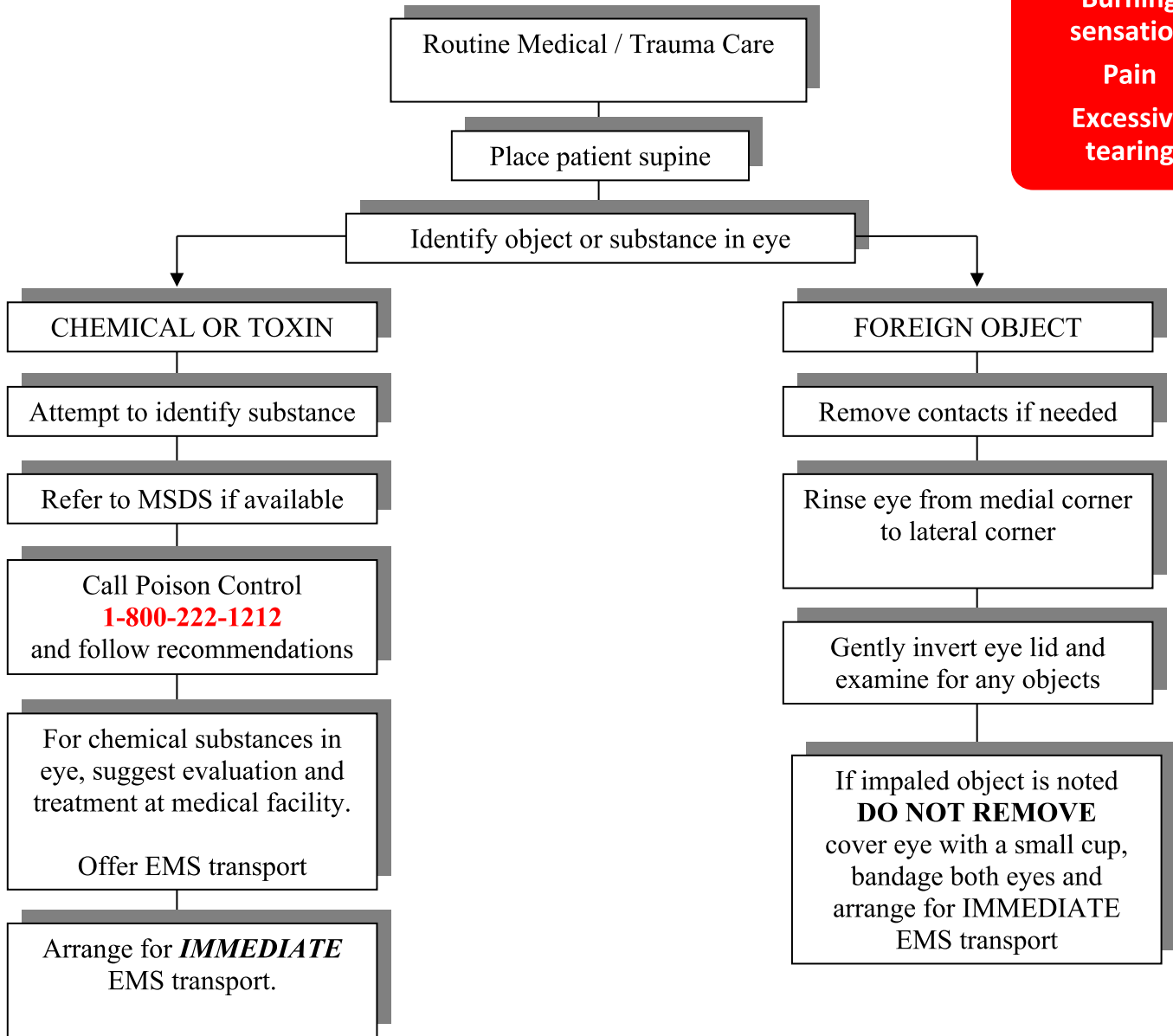

- If efforts are not successful, suspect corneal abrasion or laceration.